## LID Rating

## Other behaviors/Notes



None

Non-dyskinetic 6-OHDA lesioned rat displaying a typical hunched parkinsonian posture



Neck Dystonia (0)

Trunk Dystonia (0)

Rt Hindlimb Dystonia (0)

Rt Forelimb Dystonia (1.5)

Small amplitude RFPD (1.0)<sup>+</sup>

Orolingual (1.5)<sup>∞</sup>

Vacuous chewing at left forepaw\*

*See Animated Video 1 for*

*details\*<sup>+</sup>∞*



Neck Dystonia (2)

**Trunk Dystonia (2)**

Rt Hindlimb Dystonia (0)

Rt Forelimb dystonia (0)

Small amplitude RFPD (0)<sup>+</sup>

Orolingual (1.5)<sup>∞</sup>

Straub tail

Apparent tip toeing of hindlimbs

Sniffing/biting at the litter\*

*See Animated Video 2 for details\*<sup>+</sup>∞*



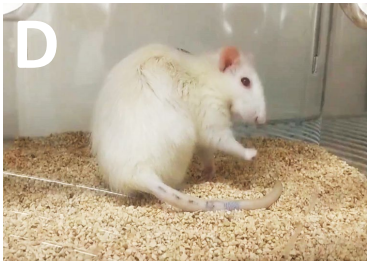

Neck Dystonia (1)

Trunk Dystonia (2)

Rt Hindlimb Dystonia (0)

Rt Forelimb dystonia (2.5)

Mixed amplitude RFPD (1.5)<sup>+</sup>

Orolingual (0.5)<sup>∞</sup>

*See Animated Video 3 for*

*details<sup>+</sup>∞*



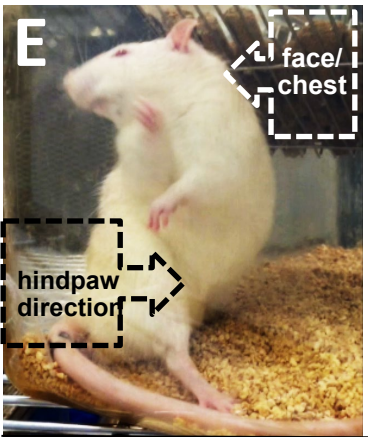

Neck Dystonia (2.5)

**Trunk Dystonia (3)**

Rt Hindlimb Dystonia (3)

Rt Forelimb dystonia (2)

Orolingual (0)

Example 2:

Neck Dystonia (3)

**Trunk Dystonia (3)**

