at - anterior tubercle of transverse process
pt - posterior tubercle of transverse process



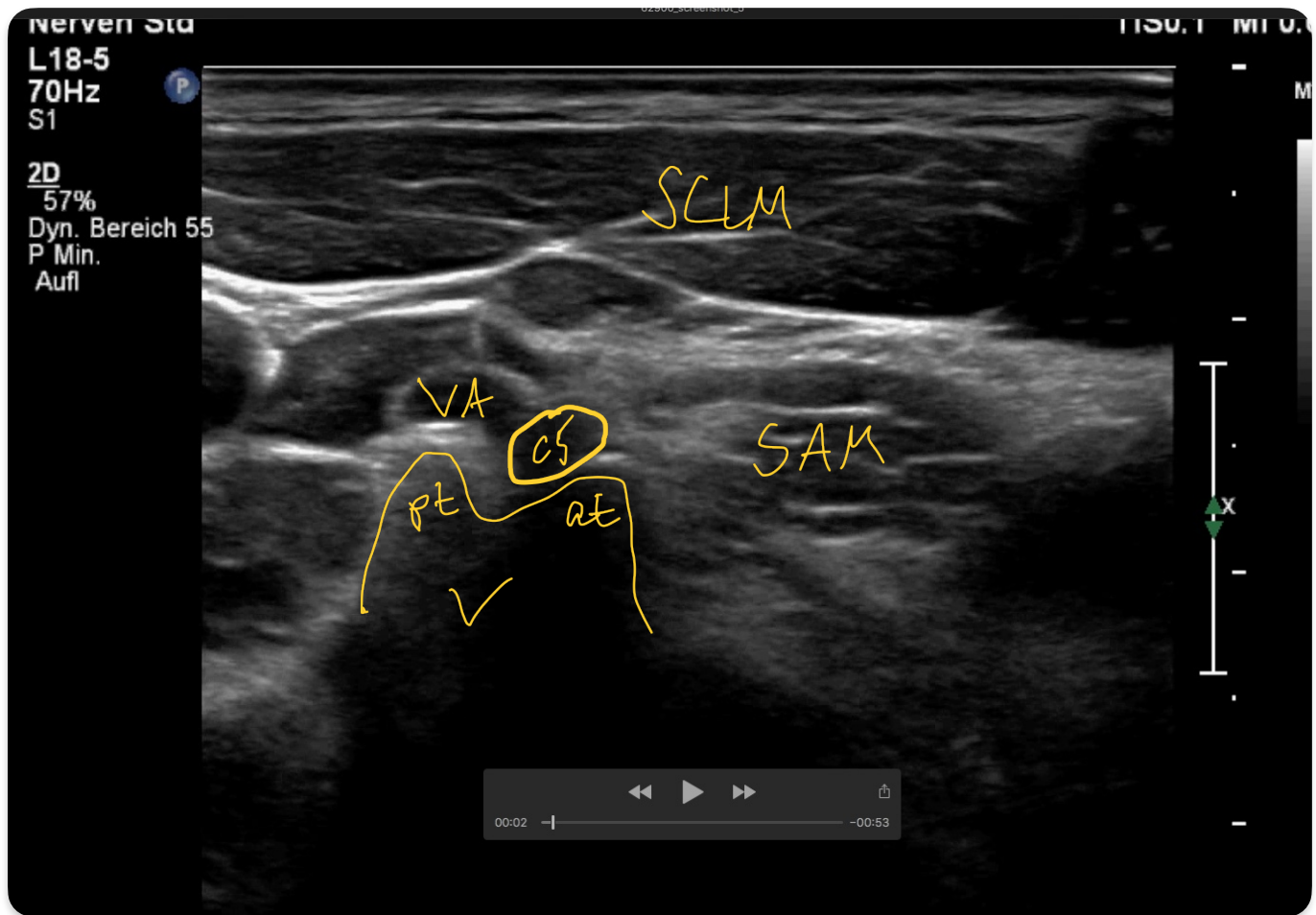

V - vertebra
SCLM - sternocleidomastoid muscle
SAM - scalenus anterior muscle
VA - vertebral artery