

FCR flexor carpi radialis

ligamentum
carpi transverse

ulnar
artery
and vein

ulnar nerve

FPL
flexor pollicis
longus

///
flexor
digitorum
superficialis
+ profundus



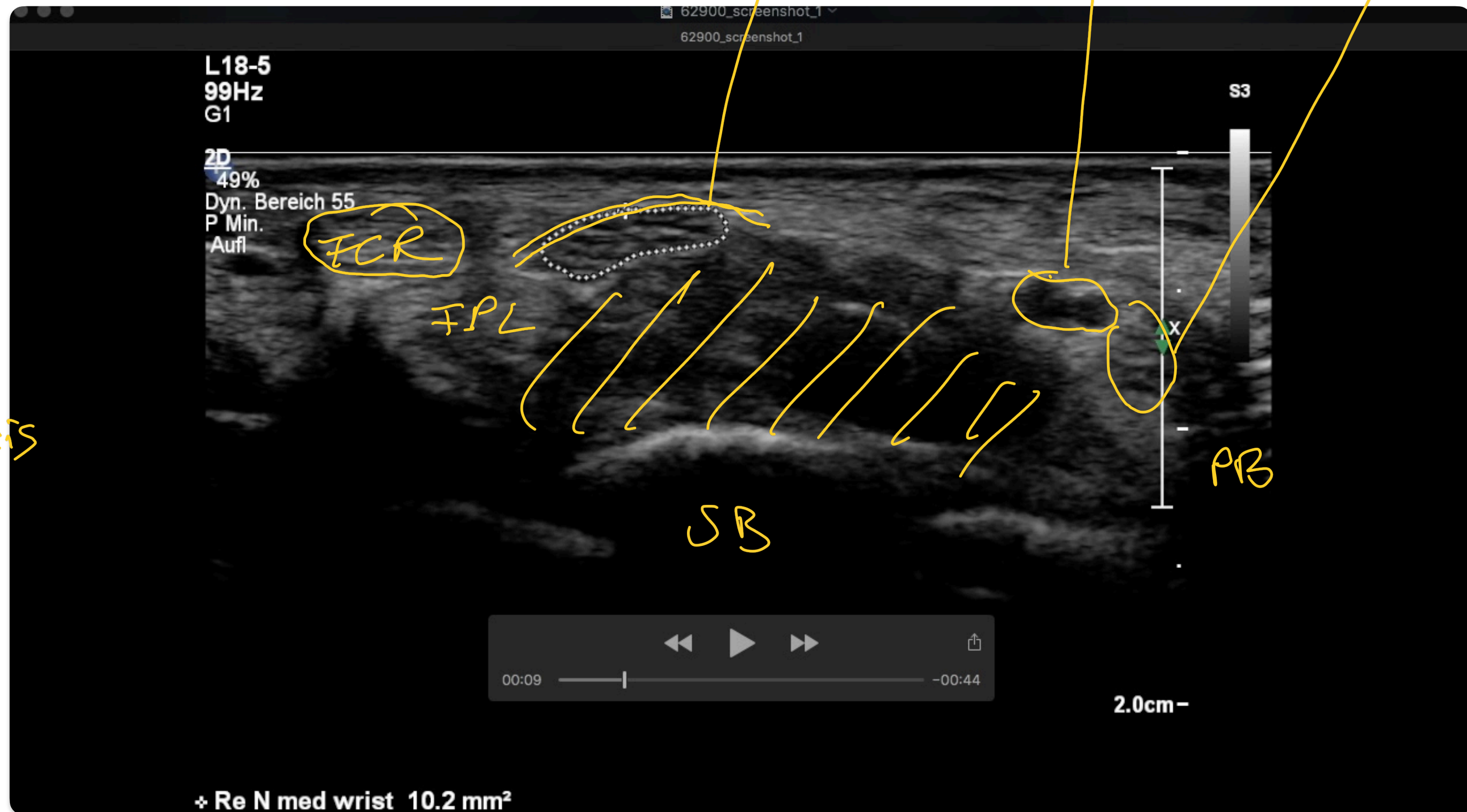

PB
Pisiforme
bone

Scaphoid
bone