radial artery
flexor carpi
radialis muscle
median nerve



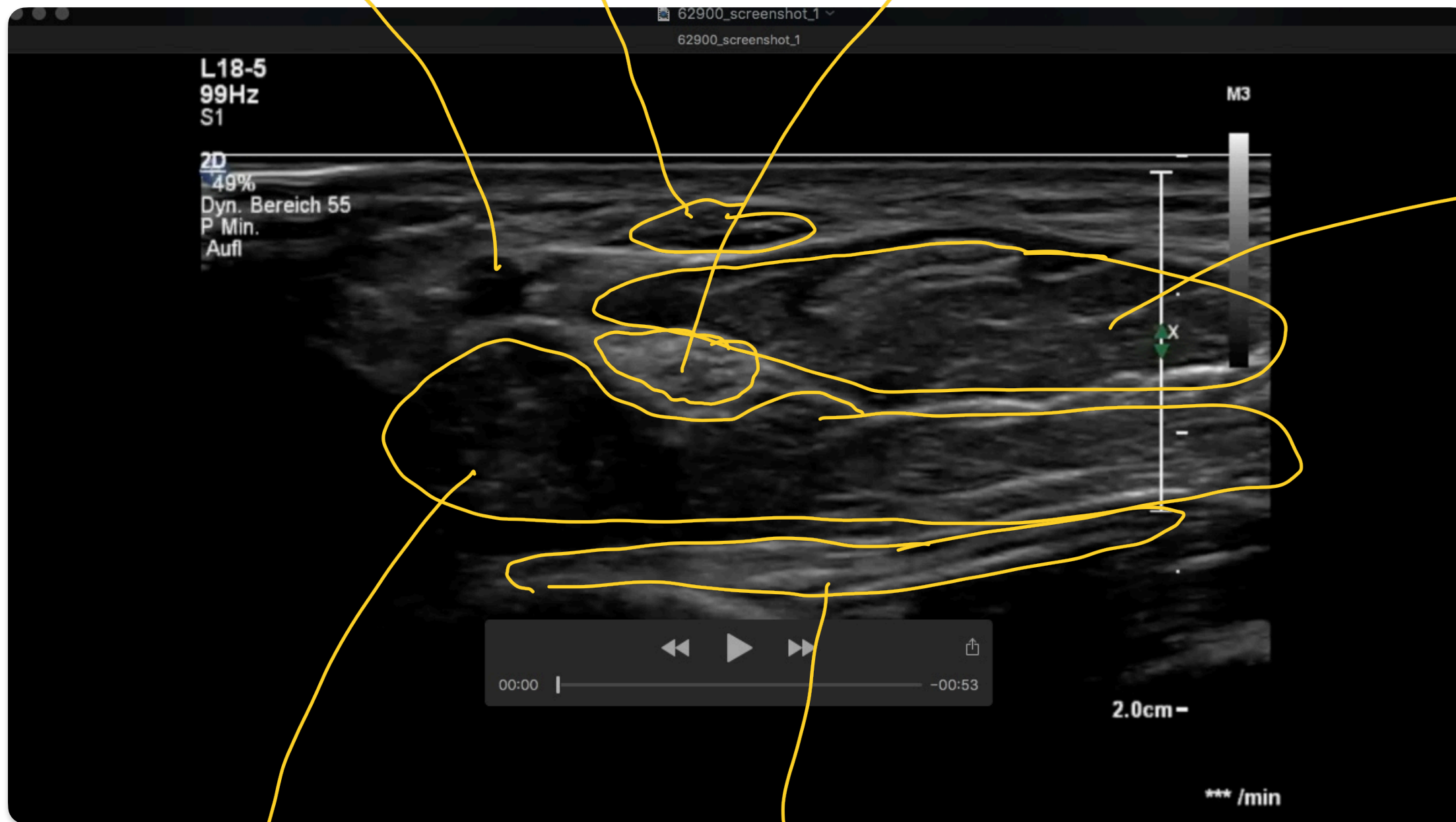

flexor digitorum
superficialis
muscle

flexor digitorum
profundus
muscle

pronator quadratus muscle